## SKULL

Eye Socket (Orbit)  
Upper Jaw (Maxilla)  
Lower Jaw (Mandible)

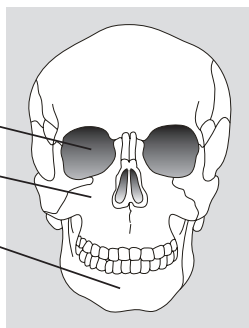

## ARM BONES

Shoulder Blade (Scapula)  
Upper Arm Bone (Humerus)

Forearm Bones

Radius  
Ulna



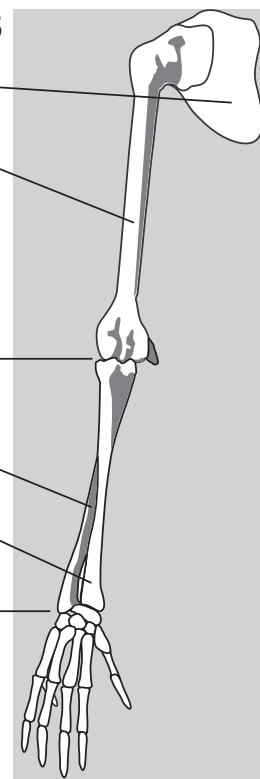

Cervical  
Spinal Nerves

Thoracic  
Spinal Nerves

Lumbar  
Spinal Nerves

Sacral  
Spinal Nerves

Intervertebral Discs

Vertebral Artery

Sacrum

Coccyx



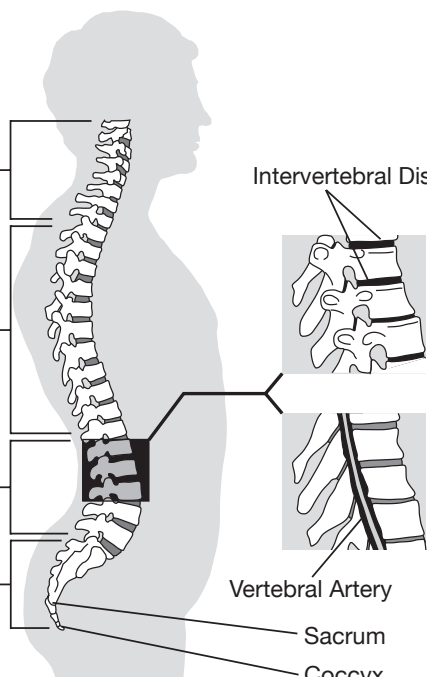

## HAND BONES

Phalanges of the hand  
Fingers  
Metacarpals  
Wrist (Carpal Bones)



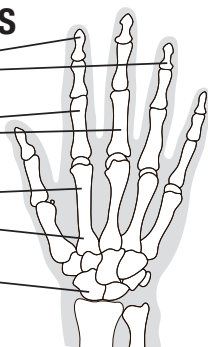

## LEG BONES

Thigh Bone (Femur)

Kneecap (Patella)

Shin Bones

Tibia  
Fibula



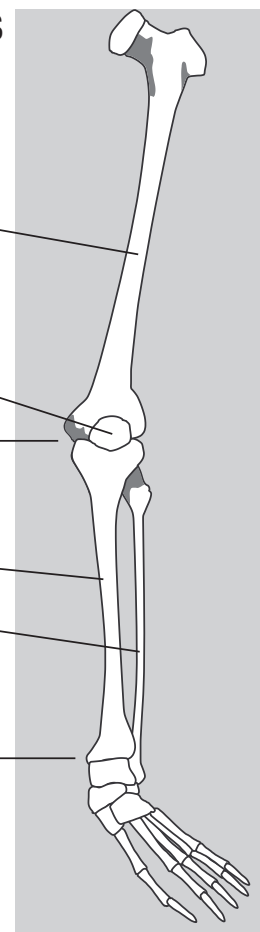

## FOOT BONES

Phalanges of the foot  
Toes  
Metatarsals  
Ankle (Tarsal Bones)





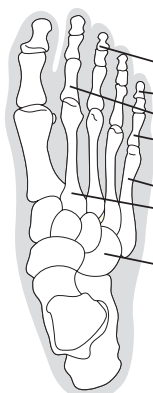

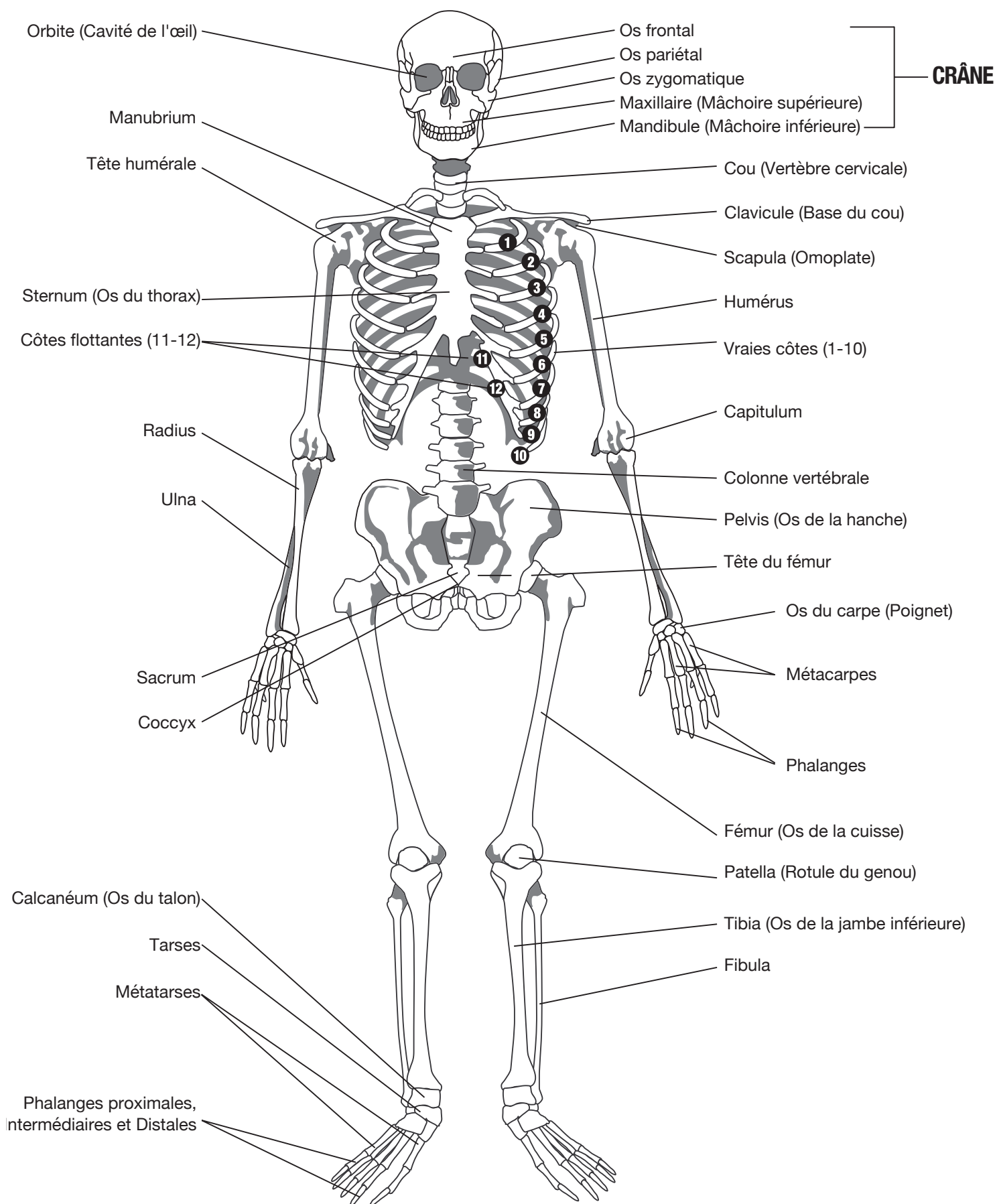

## CRÂNE

Cavité de l'œil (Orbite)  
Mâchoire supérieure (Maxillaire)  
Mâchoire inférieure (Mandibule)



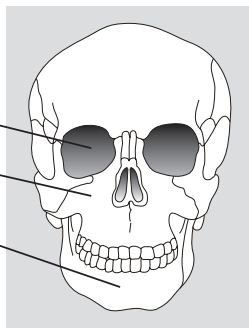

## OS DU BRAS

Os de l'épaule (Omoplate)  
Os du bras supérieur (Humérus)



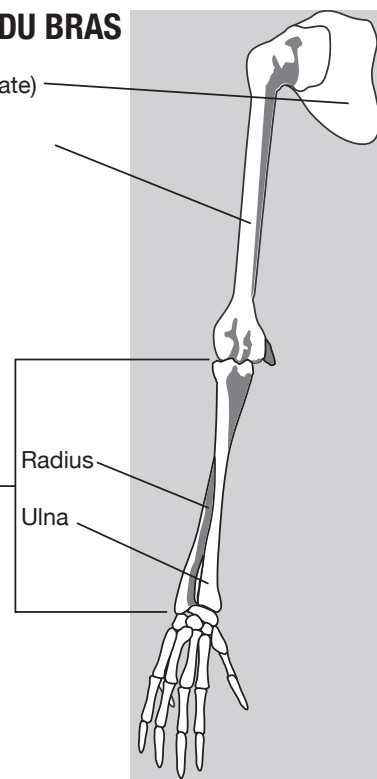

Radius  
Ulna

Os de l'avant-bras

Disques intervertébraux

Nerfs rachidiens  
cervicaux

Nerfs rachidiens  
thoraciques

Nerfs rachidiens  
lombaires

Nerfs rachidiens  
sacrés



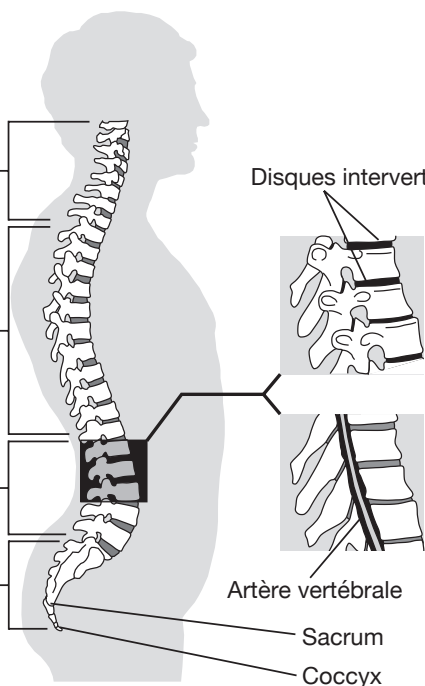

Artère vertébrale

Sacrum

Coccyx

## OS DE LA JAMBE

Os de la cuisse (Fémur)

Rotule du genou (Patella)



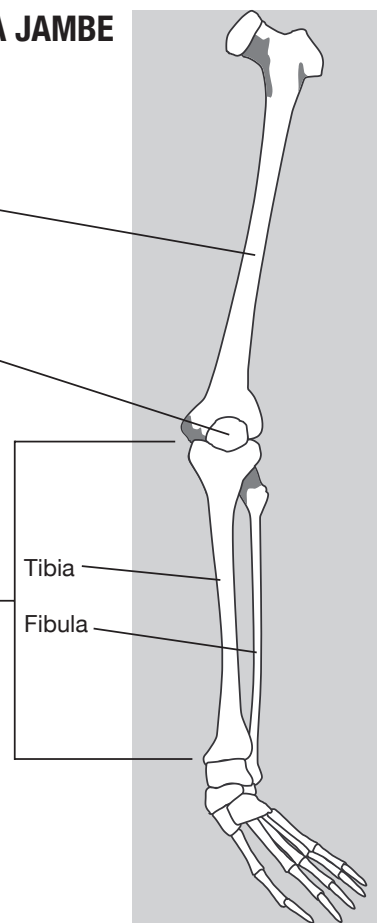

Tibia

Fibula

Os de la jambe inférieure

## OS DE LA MAIN

Phalanges de la main

Doigts

Métacarpes

Poignet (Os carpiens)



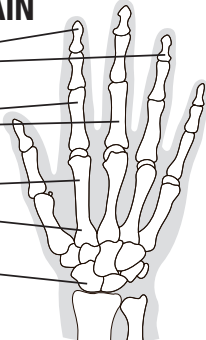

## OS DU PIED

Phalanges du pied

Orteils

Métatarses

Chevilles (Os tarsiens)



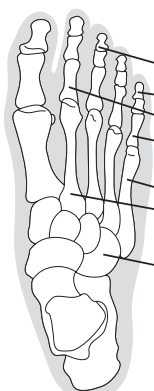

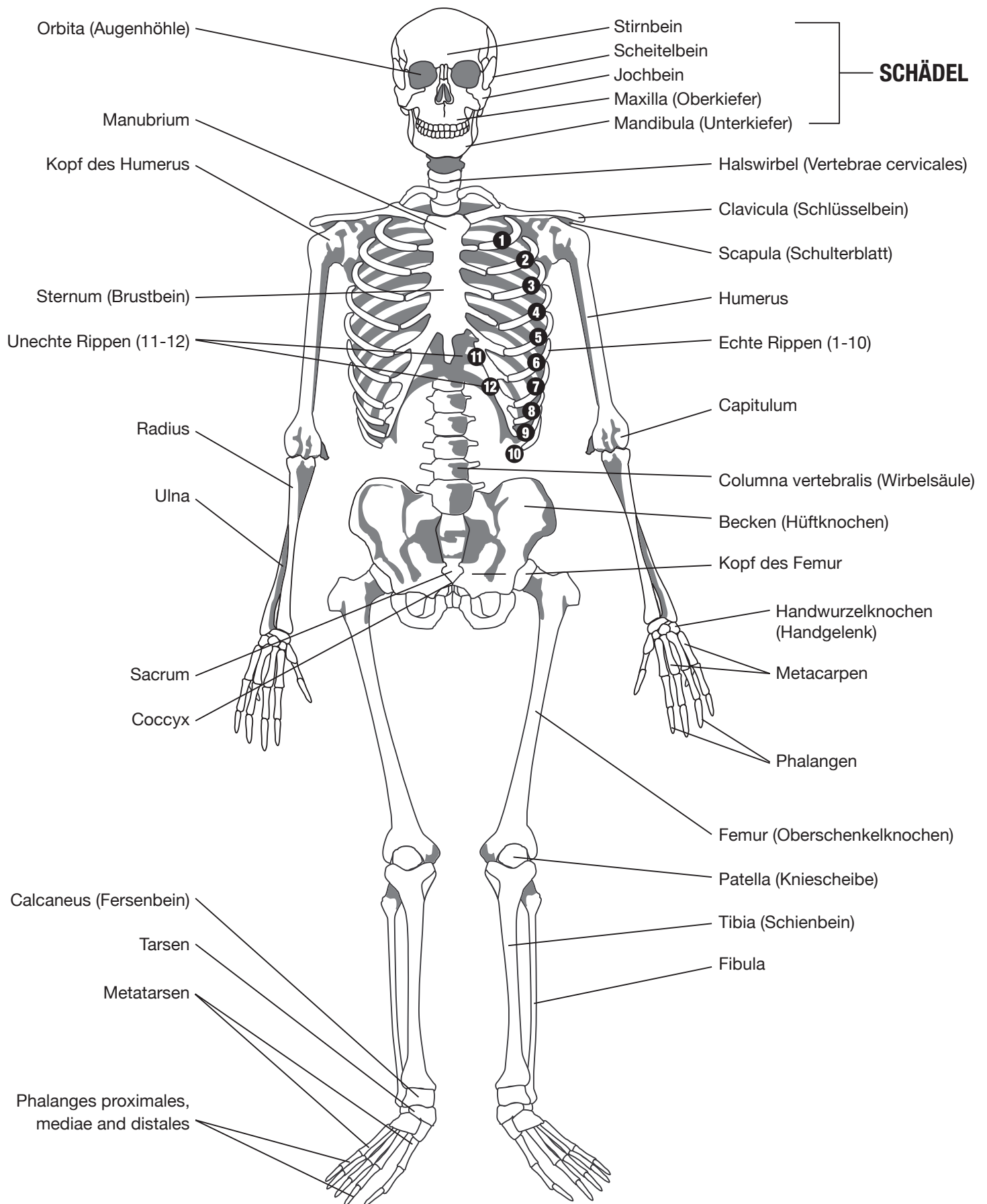

## SCHÄDEL

Augenhöhle (Orbita)

Oberkiefer (Maxilla)

Unterkiefer (Mandibula)



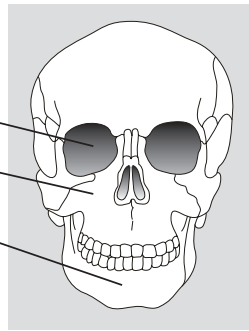

## ARMKNOCHEN

Schulterblatt (Scapula)

Oberarmknochen (Humerus)

Radius

Ulna

Unterarmknochen



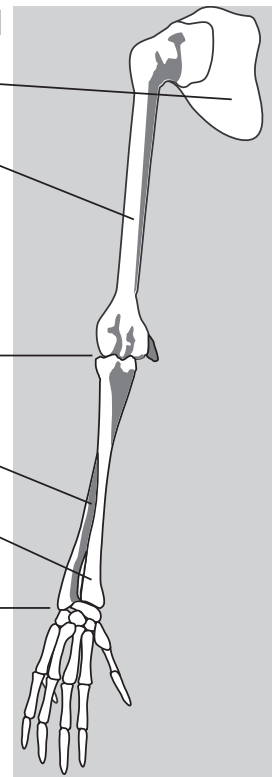

Zervikale  
Nerven

Thorakale  
Nerven

Lumbale  
Nerven

Sakrale  
Nerven

Bandscheiben

Wirbelarterie

Sacrum

Coccyx

## HANDKNOCHEN

Phalangen der Hand

Finger

Metacarpen

Handgelenk  
(Handwurzelknochen)



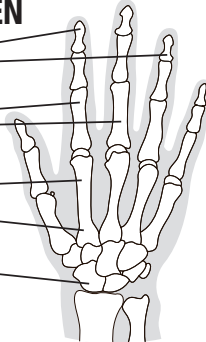

## FUßKNOCHEN

Phalangen des Fusses

Zehen

Metatarsen

Knöchel (Tarsen)



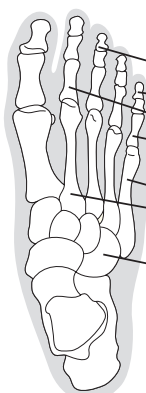

## BEINKNOCHEN

Oberschenkelknochen  
(Femur)

Kniescheibe (Patella)

Tibia

Fibula

Schienbeinknochen



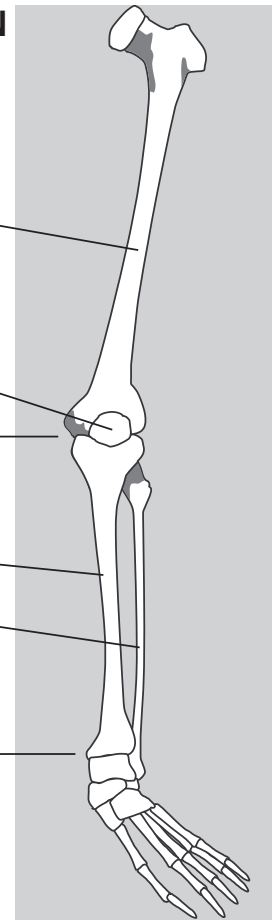

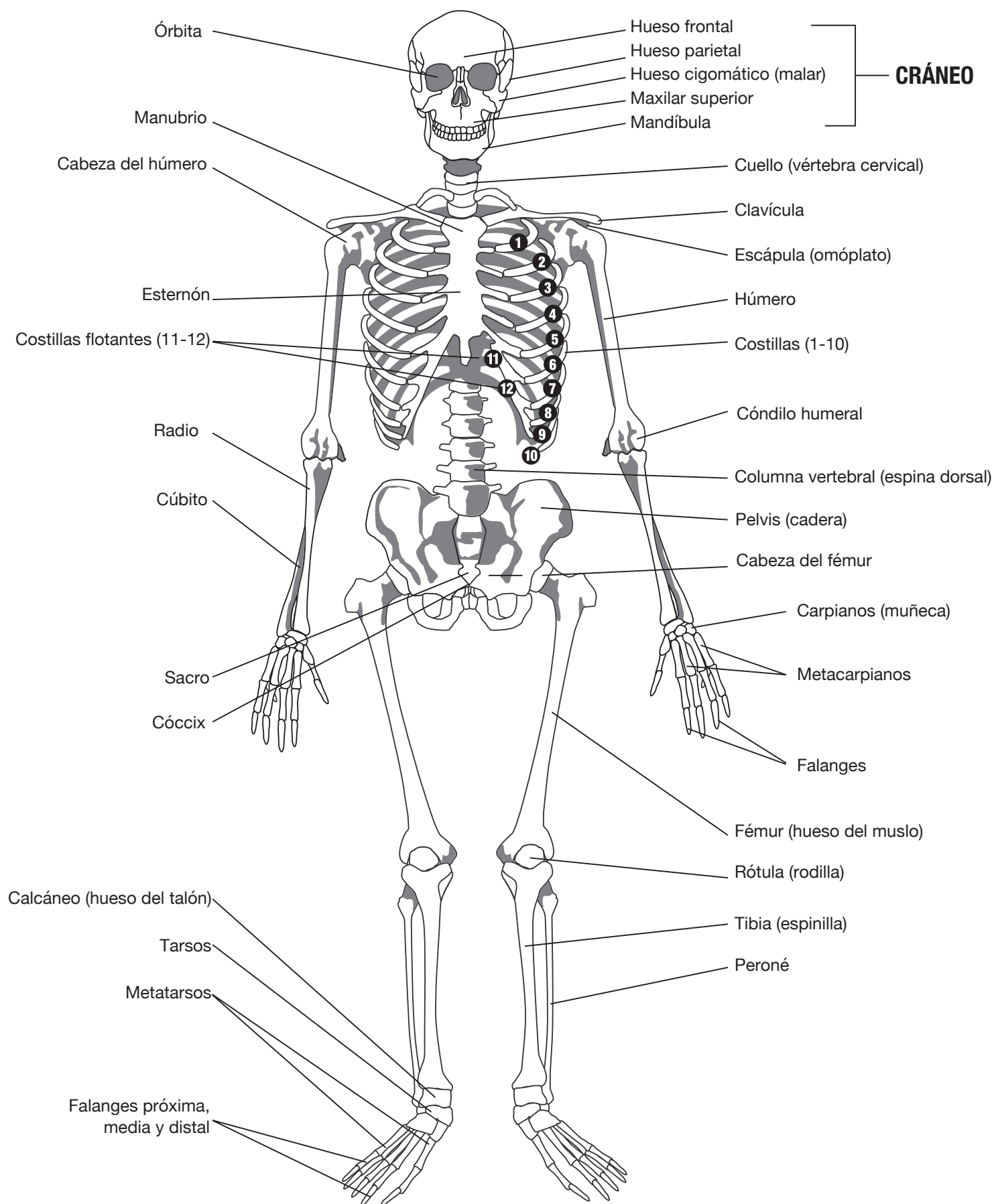

## CRÁNEO



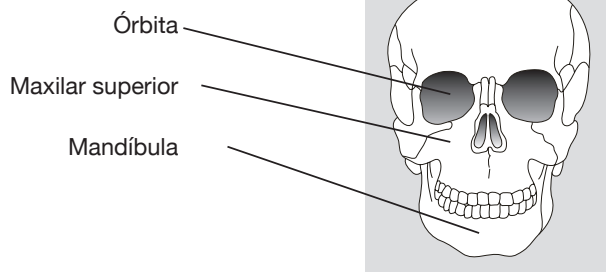

## HUESOS DEL BRAZO



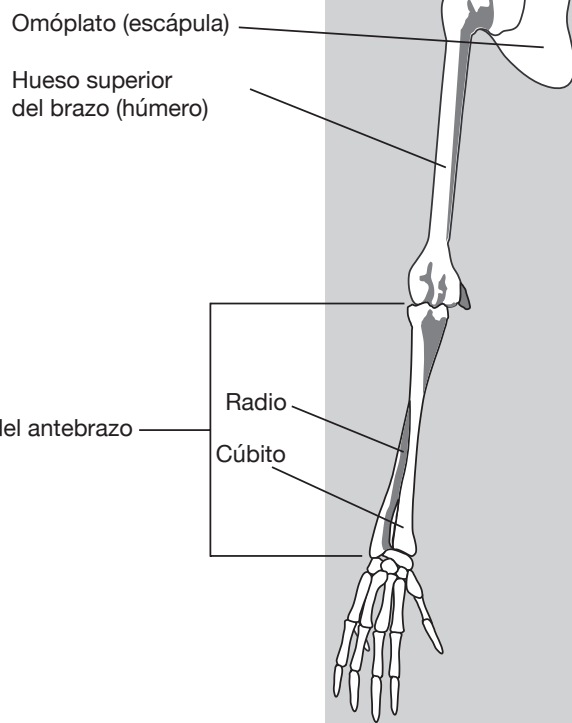

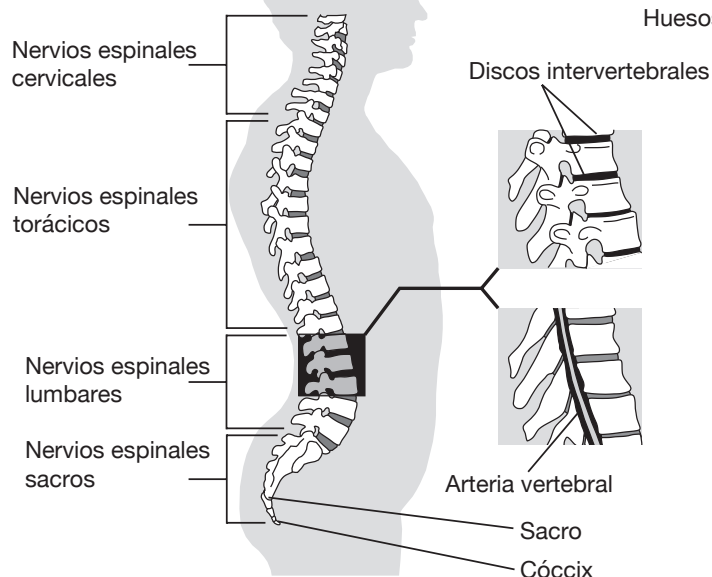

## HUESOS DE LA PIERNA



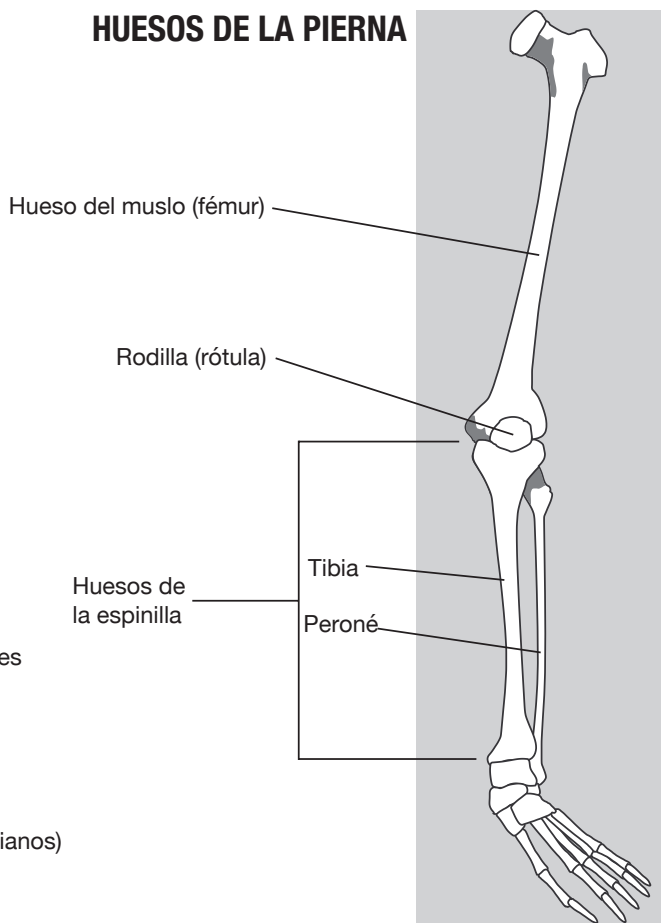

## HUESOS DE LA MANO



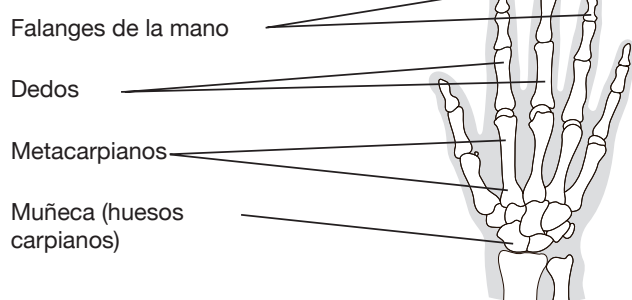

## HUESOS DEL PIE

